# Hoshino et al. Knee Surgery & Related Research https://doi.org/10.1186/s43019-021-00113-3

# Clinical outcomes of two-stage revision total knee arthroplasty in infected cases with antibiotic-loaded cement spacers produced using a handmade silicone mold

Takashi Hoshino<sup>1,2</sup>, Toshifumi Watanabe<sup>2,3\*</sup>, Yusuke Nakagawa<sup>1,2</sup>, Hiroki Katagiri<sup>2,3</sup>, Nobutake Ozeki<sup>1</sup>, Toshiyuki Ohara<sup>1</sup>, Mikio Shioda<sup>1</sup>, Yuji Kono<sup>1</sup>, Ichiro Sekiya<sup>1</sup> and Hideyuki Koga<sup>1,2</sup>

# Abstract

Purpose: This study assessed the clinical outcomes of periprosthetic joint infection patients who underwent twostage revision total knee arthroplasty with antibiotic-loaded cement spacers fabricated using a handmade silicone mold.

Materials and methods: This study included seven patients (average age 77 years, average follow-up time 54 months) who underwent surgery at our hospital between 2009 and 2013. Clinical outcomes including knee scores, function scores, knee range of motion, and walking ability at the final observation, period from the primary total knee arthroplasty to implant removal, period from implant removal to revision total knee arthroplasty, and followup period after revision total knee arthroplasty were investigated.

**Results:** At the final follow-up, the average knee range of motion was 99°, with no significant differences at each stage; average knee and function scores were 84 and 77, respectively. With cement spacers, five patients were able to walk with a t-cane. No recurrence of infection was observed.

**Conclusions:** The clinical outcomes of the current case series demonstrated good knee function with preserved walking ability, without any recurrence of periprosthetic joint infection. This study suggests that using a handmade silicone mold could be an effective option for periprosthetic joint infection after a total knee arthroplasty.

Keywords: Periprosthetic joint infection, Total knee arthroplasty, Two-stage revision, Cement spacer, Hand-made silicon mold

\* Correspondence: toshi-w@dokkyomed.ac.jp

<sup>2</sup>Department of Joint Surgery and Sports Medicine, Graduate School, Tokyo Medical and Dental University, 1-5-45 Yushima, Bunkyo-ku, Tokyo 113-8519, Japan

<sup>3</sup>Second Department of Orthopaedic Surgery, Dokkyo Medical University Saitama Medical Center, 2-1-50 Minami-Koshigaya, Koshigaya-shi, Saitama 343-8555, Japan

Full list of author information is available at the end of the article



© The Author(s), 2021 Open Access This article is licensed under a Creative Commons Attribution 4.0 International License. which permits use, sharing, adaptation, distribution and reproduction in any medium or format, as long as you give appropriate credit to the original author(s) and the source, provide a link to the Creative Commons licence, and indicate if changes were made. The images or other third party material in this article are included in the article's Creative Commons licence, unless indicated otherwise in a credit line to the material. If material is not included in the article's Creative Commons licence and your intended use is not permitted by statutory regulation or exceeds the permitted use, you will need to obtain permission directly from the copyright holder. To view a copy of this licence, visit http://creativecommons.org/licenses/by/4.0/. The Creative Commons Public Domain Dedication waiver (http://creativecommons.org/publicdomain/zero/1.0/) applies to the data made available in this article, unless otherwise stated in a credit line to the data.

**Knee Surgery** & Related Research



**Open Access** 

(2021) 33:27

# Introduction

Periprosthetic joint infection (PJI) is a serious complication after total knee arthroplasty (TKA), and its incidence after primary TKA has been reported to be 1-2%[1, 2]. Previous studies have reported that PJI was one of the main reasons for the failure of primary TKA, with problems of reinfection and lowered patient activity levels [3]. Therefore, the appropriate prevention and treatment of PJIs are crucial.

Two-stage revision is considered the gold standard treatment for chronic PJI after TKA. A recent international consensus committee suggested that articulating spacers were better than static spacers during knee resection arthroplasty without major bone loss, lack of ligamentous integrity, or major soft-tissue defects [4]. Articulating spacers have some advantages such as maintaining joint space, maintaining mobility, preventing soft-tissue atrophy, and preserving walking ability [5–7].

A previous study has demonstrated that there was no difference in the success rates between several types of spacers [8]. However, a recent meta-analysis indicated that all-cement articulating spacers have a lower postoperative reinfection rate than prosthetic articulating spacers [9]. In addition, there are different ways of making cement molds, including commercially available molds and handmade molds [10–12]. However, the optimal choice of articulating spacer remains undetermined.

Two-stage revision TKA with antibiotic-loaded cement spacers using a handmade silicone mold was performed at our hospital; the method is easy and economical, and the cement implant size can be adjusted. The purpose of this study was to introduce our methods and to examine the midterm outcomes of PJI cases after primary TKA treated with antibiotic-loaded cement spacers produced using a handmade silicone mold. The hypotheses of this study was that antibiotic-loaded cement spacers produced using handmade silicone molds would be effective for PJI and preserve knee function.

# Material and methods

This study was approved by the Institutional Review Board, and written informed consent was obtained from all the patients. The patients gave their consent for publication of the data concerning the case. All surgeries were performed by four experienced orthopedic surgeons (TaM, TW, NS, ToM), and four surgeons evaluated the clinical outcomes.

#### Patients

In the current study, patients who underwent surgery with antibiotic-loaded cement spacers produced using handmade silicone mold at the hospital between 2009 and 2013 and revision TKA later and who were followed up at the hospital were included. The exclusion criteria were as follows: (1) only irrigation and debridement cases and (2) cement implant was performed, but revision TKA was not performed. The knee scores, function scores, knee range of motion, and walking ability before the first-stage (first) surgery, before the second-stage (second) surgery, and at the final observation, along with the period from the primary TKA to implant removal, period from implant removal to revision TKA, and follow-up period after revision TKA were investigated.

### Treatment strategy

Patients who had undergone primary TKA at our hospital or other hospitals during the research period were diagnosed with PJI based on physical examination, local findings, laboratory data, synovial-fluid culture tests, and imaging tests. If a patient was taking antibiotics, the antibiotics were discontinued, and the synovial fluid was collected for bacteriological culture.

Before the first surgery, handmade silicone molds of the same size as the primary TKA (Fig. 1A, B) were fabricated. A hydrophilic vinyl polysiloxane impression material (Exafine putty; GC Corporation, Tokyo, Japan), which is a popular impression material used in dental science, was used. Trial components were used to create handmade silicone molds.



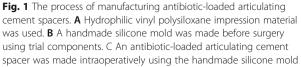

At the first surgery, infected synovial fluid and synovium were collected intraoperatively and submitted for bacteriological culture. After removing the primary implants, the infectious soft tissue including the synovium and cement were debrided. Thereafter, the whole infected knee was irrigated with 6 L or more of normal saline [13], and soaked with 1 L of 0.35% povidone-iodine for 3 min [14]. Finally, antibiotic-loaded cement spacers were implanted (Fig. 2A-C). The antibiotic-loaded cement spacers were fabricated using a handmade silicone mold during surgery (Fig. 1C). Cemex bone cement (Tecres, Verona, Italy) was used because of its low maximum polymerization temperature [15]. Bone cement was mixed with 2 g vancomycin and 180 mg tobramycin per 40 g of each package [16].

Postoperatively, full weightbearing, quadriceps muscle setting, and range of motion exercises were started the day after surgery, and gait exercises were encouraged 3–4 days postoperatively [17]. Patients received intravenously administered antibiotic therapy for about a week, until laboratory data were almost normalized (white blood cell count, normal; C-reactive protein level, < 1.0 mg/dL; erythrocyte sedimentation rate, reduced to normal range). Subsequently, patients were given orally administered antibiotics continuously for approximately 3 months. The orally administered antibiotics were selected based on culture results. The wound status,

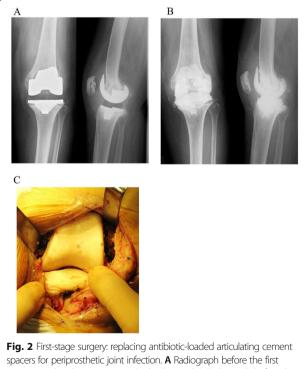

spacers for periprosthetic joint infection. **A** Radiograph before the first surgery. Implant loosening was clearly observed. **B** Radiograph before the second surgery. Antibiotic-loaded articulating cement spacers were implanted. **C** Macroscopic image of articulating cement spacers

radiographic findings, and laboratory data were observed regularly.

The second revision surgery was scheduled when the infection had beens controlled, as confirmed by normalized local findings, laboratory data, and a negative bacteriological culture of the joint fluid after at least 2 weeks of antibiotic discontinuation. A negative culture, at least twice, was mandatory. In the case of rheumatoid arthritis (RA), if the laboratory data were not negative, normalized local findings and negative cultures were confirmed at least twice.

During the second surgery, the synovium was collected intraoperatively; if there were fewer than five leukocytes in a high-power field by intraoperative cell count, revision surgery was performed as scheduled (Fig. 3 A-B). Contrastingly, an illustration of five or more leukocytes indicated the presence of infection, and the antibioticloaded cement spacer was placed in position again. However, there were no cases of cement spacer reimplantation in the current study. NexGen<sup>®</sup> LCCK system (Zimmer, Warsaw, IN, USA) was used for the second revision surgery. Orally administered antibiotics are not usually administrated after revision TKA .

### Statistics

Statistical analyses were performed using IBM SPSS (Version 26.0, IBM Corp, Armonk, NY, USA). Knee range of motion and knee society scores before the first and second surgeries, and at the final observation were compared using the Friedman test followed by the Bonferroni correction for multiple tests. Post hoc power analysis for non-parametric tests was performed using G-power 3.1 calculation software (Kiel University, Kiel, Germany) as described previously [18], and it revealed that, with an alpha of 0.05, a power of 0.68 was achieved for knee score. A *P* value < 0.05 was considered significant.

# Results

Between 2009 and 2013, 14 patients with PJI were treated at this hospital. Six patients underwent only irrigation and debridement, and one patient did not undergo revision TKA since he did not want to undergo this owing to his unstable general condition and because he was able to walk with a cement implant. After applying all the exclusion criteria, seven patients were finally included in the study (Fig. 4).

The patients' demographic and clinical data are summarized in Table 1. The patients included four women and three men. The cultured organisms included methicillin-resistant *S. aureus* (MRSA), *E. faecalis*,  $\alpha$ streptococcus,  $\beta$ -streptococcus, *S. capitis*, *S. bovis*, and various unknown bacteria. The RA patient's C-reactive protein level and erythrocyte sedimentation rate were improved but did not return to negative. The revision

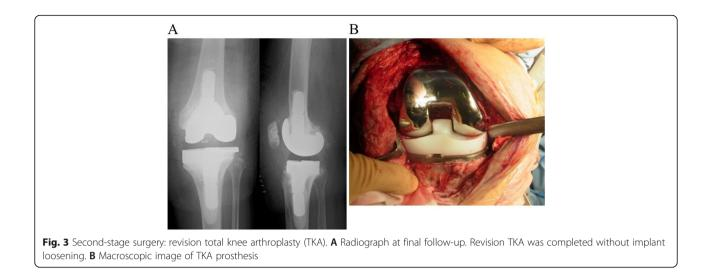

TKA was performed after confirming normalized local findings and negative culture twice.

Patients' clinical data are presented in Table 2. The average time from primary TKA to cement spacer implantation was  $28 \pm 16$  months (range, 10-53 months). The average time from cement spacer to revision TKA was  $6 \pm 3$  months (range, 3-12 months). During follow-up, one of the seven patients died from other non-related diseases. The average follow-up time after revision TKA was  $54 \pm 28$  months (range, 11-90 months). There were no cases of cement spacer reimplantation in the current study, and all revision cases had no recurrence of infection at the final follow-up.

The average knee range of motion was  $90^{\circ} \pm 22^{\circ}$  before the first surgery,  $91^{\circ} \pm 19^{\circ}$  before the second surgery, and  $99^{\circ} \pm 22^{\circ}$  at the final follow-up. There was no significant difference in the range of motion between the surgeries.

Regarding the knee society scores, the average knee score was  $84 \pm 10$ , and the function score was  $77 \pm 14$  at the final follow-up. Both scores significantly improved between surgeries.

The patients who received cement spacers before the second surgery were able to walk in five cases with a t-cane, in one case with double t-cane, and in one case with a walker. The walking ability was maintained after the first surgery.

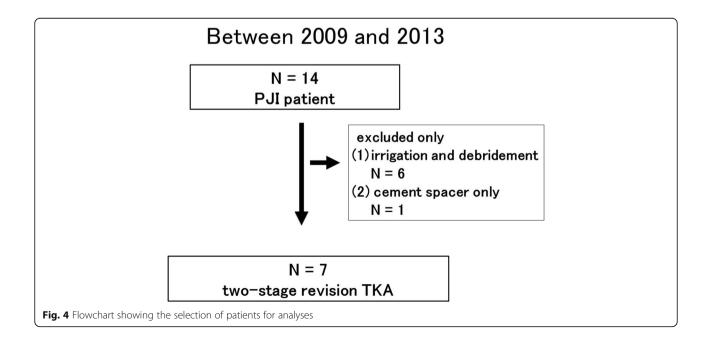

Case	Age at the 1 <sup>st</sup> surgery	Gender	Diagnosis	Organism	Past medical history		
1	81	Female	OA	E.faecalis	HT, DL		
2	70	Female	OA	a-streptococcus	None		
3	85	Female	OA	Unknown	Cholecystitis		
4	75	Female	OA	S.capitis	DL		
5	80	Male	RA	S.bovis	Stomach cancer, HT		
6	82	Male	OA	β-streptococcus	OMI		
7	76	Female	OA	MRSA	DM, HT		

 Table 1 Patient's demographic data

Abbreviations: OA Osteoarthritis, RA Rheumatoid arthritis, E.faecalis Enterococcus faecalis, MRSA Methicillin-resistant Staphylococcus aureus, S.captitis Staphylococcus capitis, S.bovis Streptococcus bovis, HT Hypertension, DL Dyslipidemia, OMI Old myocardial infarction, DM Diabetes

#### Discussion

The most important finding of the current study was that the range of motion was preserved and most of the patients could walk with a t-cane during cement spacer implantation. Knee function was maintained between the first and second surgeries. There was no recurrence of infection during the observation period.

In the current study, articulating all-cement spacers were used for patients with PJI. Articulating spacers have been commonly used for PJI and several types have been reported [16]. Further, the all-cement spacer is an articulating spacer. Several industrial preformed polymethylmethacrylate (PMMA) spacers, such as the Spacer-K<sup>®</sup> (Teres S.P.A, Verona, Italy) or the Inter Space Knee<sup>®</sup> (Exactech Inc., Gainesville, FL, USA) are available. These commercially manufactured antibiotic-containing spacers are designed as ultra-congruent condylar knee prostheses. Castellis et al. [19] reported that articulating spacers for infected TKA improved patient quality of life between stages and reduced social costs. Although preformed spacers may reduce the operating time, they have problems such as limited size variations and the inability to fit all patients' knees. In addition, they contain limited dose of antibiotics and are more expensive than other spacers. Another option for the articulating spacer is the use of a handmade spacer made using intraoperative molds, such as commercial molds, bone cement molds, and silicone molds. For instance, it is easy to make a cement spacer from commercial molds, such as Stage One® (Biomet, Warsaw, IN, USA) [12], however, these molds are expensive and have limited size variations. These spacers do not have a post-cam design or stem. However, Stephen et al. [20] modified the technique and attached a rod covered with antibiotic-impregnated cement to the spacer.

Table 2 Patient's	clinical	data
-------------------	----------	------

Case									Knee society score					
	Interval (month)		F/U (month)	Range of motion		Walking ability		Knee score			Function score			
	Pre -1st	1st- 2nd	Final	Pre- 1st	Pre- 2nd	Final	1st-2nd	post 2nd	Pre- 1st	Pre- 2nd	Final	Pre- 1st	Pre- 2nd	Final
1	23	7	77	-8 - 50	-10 - 100	0 - 100	T-cane	Independent	28	68	92	30	55	90
2	23	5	48	10 - 85	0 - 100	0 - 90	T-cane	Independent	32	70	73	30	55	90
3	53	12	11	-2 - 115	0 - 120	3 - 135	T-cane	T-cane	43	79	95	15	45	85
4	13	5	90	-2 - 85	-2 - 70	10 - 70	Walker	Walker	37	59	67	5	35	50
5	46	3	26	0 - 120	15 - 100	12 - 125	Double- cane	T-cane	49	70	87	15	25	75
6	28	4	64	0 - 90	0 - 80	0 - 100	T-cane	T-cane	43	71	88	20	30	75
7	10	7	60	5 - 90	10 - 80	0 - 100	T-cane	T-cane	43	76	88	30	55	75
Mean ± SD	28 ± 16	6 ± 3	54 ± 28	90 ± 22	91 ± 19	99 ± 22	-	-	39 ±7	70 ± 6	84 <sup>a</sup> ± 10	21 ± 10	43 ± 13	77 <sup>b</sup> ± 14
Range	10-53	3-12	11-90	58-120	70-120	60-132	′_	'_	28-49	59-79	67-92	5-30	25-55	50-90

Abbreviations: *Pre* Pre-operation,  $1^{st}$  First stage surgery,  $2^{nd}$  Second stage surgery, *Final* Final observation, *F/U* Follow-up  ${}^{a}P < 0.01$ , vs Pre  $1^{st}$  surgery

 $^{b}P < 0.01$ , vs Pre 1 surgery  $^{b}P < 0.01$ , vs Pre 1<sup>st</sup> surgery

Regarding the intraoperative mold, Shen et al. [21] reported that they made a custom mold intraoperatively with bone cement using trial components. The advantage of this method is that a mold of the same size as the original prosthesis can be made; however, sterile paraffin oil is needed to prevent adherence of the cement to the mold. Regarding the handmade silicone mold, Durbhakula et al. [10] reported on the vacuum-injected silicone mold. Su et al. [22] reported a technique similar to ours that revealed good clinical outcomes without recurrence of infection.

Compared with other studies using the silicone mold, a hydrophilic vinyl polysiloxane impression material that is popular in dental science was used in this study; this putty-type material allows for easy fabrication of the mold and is cheaper than the commercial mold. Su et al. also used a putty-type silicone impression material. [22]. Their features are similar to those of this method, although there is a difference in the bone cement. The Cemex bone cement used in this study had a low maximum polymerization temperature and, therefore, a low risk of antibiotic deactivation [15].

A combination of two antibiotics in acrylic bone cement spacers for PJI is the gold standard treatment. A previous study has demonstrated that the combination of vancomycin and tobramycin in bone cement increased the elution of both antibiotics from bone cement [23]. Another study reported that antibiotic loading in higher doses in acrylic bone cement did not necessarily lead to enhanced antibiotic elution [24]. In this study, we mixed 2 g vancomycin and 180 mg tobramycin into 40 g of one bone cement package. There were no cases of infection recurrence or breakage of cement spacers indicating that the choice of antibiotic ratio was effective.

Regarding knee function, the current study illustrated that walking ability and knee range of motion were maintained before and after the second surgery. A previous review indicated that the articulating spacer group had a significantly higher range of motion than the static spacer group [25]. Durbhakula et al. demonstrated that minimal soft-tissue contracture and minimal bone loss were encountered during articulation of cement spacers [10]. Castelli et al. reported that the mean ROM was 77° (range, 10-100°) and 77% of patients used only one crutch, and approximately 40% of patients with articulating spacer were capable of walking without crutches [19]. The results of this study are comparable to those of previous related studies. Furthermore, we allowed patients to walk fully weightbearing with a cement spacer that might have contributed to their ability to walk. Considering the average age of 82 years at follow-up, the knee function of the patients was well maintained throughout the treatment.

Regarding reinfection after revision TKA, some previous studies have reported a high success rate of twostage revision TKA, although reinfection cases were observed more than 7 years after revision TKA. [26–28]. Mortazavi et al. reported that culture-negative or methicillin-resistant PJI increased the risk of failure [29]. In this study, there was one case of MRSA and one culture-negative case. During the follow-up period, although there were no cases of reinfection, careful longterm observation of such cases is essential.

This study had several limitations. First, the sample size was small. The current study was not sufficiently powered for clinical outcomes and, thus, was likely underpowered in detecting them, although there was a tendency for clinical results to improve. Second, the follow-up period ranged from short to medium. A longer follow-up study with more patients is necessary to verify the results of this study. Third, as revision surgeries were performed by four surgeons, surgical results and assessments might be heterogeneous. Finally, the current study was a retrospective case series, and this hospital was a tertiary referral hospital that could have introduced selection and recall bias. Four patients in this study underwent primary TKA in other hospitals.

The strength of this method is that it is an easier and more economical cement spacer than the commercially available molds. Furthermore, the cement spacers used in this study depicted clinical outcomes comparable to those of other spacers. Therefore, the clinical relevance of this study is that this method could be a treatment option for PJI cases.

#### Conclusions

Clinical outcomes of PJI cases after two-stage revision TKA with antibiotic-loaded cement spacers produced using a handmade silicone mold revealed good knee function with preserved walking ability without recurrence of PJI. This study suggests that using a handmade silicone mold could be an effective option for PJI after TKA.

#### Acknowledgements

The authors thank Atsushi Okawa, MD, PhD, for continuous support, Miyoko Ojima for the management of our department, and "Editage" (www.editage. com) for the English language editing.

#### Authors' contributions

Substantial contributions to study conception and design: TH, TW. Substantial contributions to the acquisition, analysis, and interpretation of data: TH, TW, YN, HKa, NO, TO, MS, YK, IS, and HKo. Drafting the article or revising it critically for important intellectual content: TH, TW, YN, and HKo. All the authors read and approved the final manuscript.

#### Funding

The authors have no financial support.

#### Declarations

#### Ethics approval and consent to participate

This study was approved by the Institutional Review Board of the Tokyo Medical and Dental University (research protocol identification number: 1145).

#### Consent for publication

Written informed consent was obtained from all participants included in this study.

#### **Competing interests**

The authors have no competing interests to declare.

#### Author details

<sup>1</sup>Department of Orthopaedic Surgery, Tokyo Medical and Dental University Hospital of Medicine, 1-5-45 Yushima, Bunkyo-ku, Tokyo 113-8519, Japan. <sup>2</sup>Department of Joint Surgery and Sports Medicine, Graduate School, Tokyo Medical and Dental University, 1-5-45 Yushima, Bunkyo-ku, Tokyo 113-8519, Japan. <sup>3</sup>Second Department of Orthopaedic Surgery, Dokkyo Medical University Saitama Medical Center, 2-1-50 Minami-Koshigaya, Koshigaya-shi, Saitama 343-8555, Japan.

#### Received: 10 February 2021 Accepted: 5 August 2021 Published online: 28 August 2021

#### References

- Matsen Ko LJ, Yoo JY, Maltenfort M, Hughes A, Smith EB, Sharkey PF (2016) The effect of implementing a multimodal approach on the rates of periprosthetic joint infection after total joint arthroplasty. J Arthroplasty 31(2):451–455
- Terteliene E, Grigaitis K, Robertsson O, Stucinskas J, Tarasevicius S, Porvaneckas N, Venalis A (2019) Inadequate evaluation and management of suspected infections after TKA surgery in Lithuania: a retrospective study of 2,769 patients with 2-year follow-up. Acta Orthop 90(4):373–376
- Koh CK, Zeng I, Ravi S, Zhu M, Vince KG, Young SW (2017) Periprosthetic joint infection is the main cause of failure for modern knee arthroplasty: an analysis of 11,134 knees. Clin Orthop Relat Res 475(9):2194–2201
- 4. Abdel MP, Barreira P, Battenberg A, Berry DJ, Blevins K, Font-Vizcarra L, Frommelt L, Goswami K, Greiner J, Janz V, Kendoff DO, Limberg AK, Manrique J, Moretti B, Murylev V, O'Byrne J, Petrie MJ, Porteous A, Saleri S, Sandiford NA, Sharma V, Shubnyakov I, Sporer S, Squire MW, Stockley I, Tibbo ME, Turgeon T, Varshneya A, Wellman S, Zahar A (2019) Hip and knee section, treatment, two-stage exchange spacer-related: proceedings of International Consensus on Orthopedic Infections. J Arthroplasty 34(25): S427–SS38
- Guild GN 3rd, Wu B, Scuderi GR (2014) Articulating vs. static antibiotic impregnated spacers in revision total knee arthroplasty for sepsis. A systematic review. J Arthroplasty 29(3):558–563
- Voleti PB, Baldwin KD, Lee GC (2013) Use of static or articulating spacers for infection following total knee arthroplasty: a systematic literature review. J Bone Joint Surg Am 95(17):1594–1599
- Romano CL, Gala L, Logoluso N, Romano D, Drago L (2012) Two-stage revision of septic knee prosthesis with articulating knee spacers yields better infection eradication rate than one-stage or two-stage revision with static spacers. Knee Surg Sports Traumatol Arthrosc 20(12):2445–2453
- Nodzo SR, Boyle KK, Spiro S, Nocon AA, Miller AO, Westrich GH (2017) Success rates, characteristics, and costs of articulating antibiotic spacers for total knee periprosthetic joint infection. Knee 24(5):1175–1181
- Yu Q, Luo M, Wu S, Lai A, Sun Y, Hu Q, He Y, Tian J (2019) Comparison of infection eradication rate of using articulating spacers containing bio-inert materials versus all-cement articulating spacers in revision of infected TKA: a systematic review and meta-analysis. Arch Orthop Trauma Surg 139(5):695–707
- Durbhakula SM, Czajka J, Fuchs MD, Uhl RL (2004) Antibiotic-loaded articulating cement spacer in the 2-stage exchange of infected total knee arthroplasty. J Arthroplasty 19(6):768–774
- Hsu YC, Cheng HC, Ng TP, Chiu KY (2007) Antibiotic-loaded cement articulating spacer for 2-stage reimplantation in infected total knee arthroplasty: a simple and economic method. J Arthroplasty 22(7):1060–1066
- Van Thiel GS, Berend KR, Klein GR, Gordon AC, Lombardi AV, Della Valle CJ (2011) Intraoperative molds to create an articulating spacer for the infected knee arthroplasty. Clin Orthop Relat Res 469(4):994–1001
- Jiranek WA, Waligora AC, Hess SR, Golladay GL (2015) Surgical treatment of prosthetic joint infections of the hip and knee: changing paradigms? J Arthroplasty 30(6):912–918
- Brown NM, Cipriano CA, Moric M, Sporer SM, Della Valle CJ (2012) Dilute betadine lavage before closure for the prevention of acute postoperative deep periprosthetic joint infection. J Arthroplasty 27(1):27–30

- 15. Kühn KD (2000) Up to date comparison of physical and chemical properties of commercial materials. Bone Cements Springer, Berlin, pp 27–29
- Mazzucchelli L, Rosso F, Marmotti A, Bonasia DE, Bruzzone M, Rossi R (2015) The use of spacers (static and mobile) in infection knee arthroplasty. Curr Rev Musculoskelet Med 8(4):373–382
- Watanabe T, Koga H, Katagiri H, Otabe K, Nakagawa Y, Muneta T, Sekiya I, Jinno T (2020) Coronal and sagittal laxity affects clinical outcomes in posterior-stabilized total knee arthroplasty: assessment of well-functioning knees. Knee Surg Sports Traumatol Arthrosc. 28(5):1400-1409.
- Faul F, Erdfelder E, Buchner A, Lang AG (2009) Statistical power analyses using G\*Power 3.1: tests for correlation and regression analyses. Behav Res Methods 41(4):1149–1160
- Castelli CC, Gotti V, Ferrari R (2014) Two-stage treatment of infected total knee arthroplasty: two to thirteen year experience using an articulating preformed spacer. Int Orthop 38(2):405–412
- Incavo SJ, Russell RD, Mathis KB, Adams H (2009) Initial results of managing severe bone loss in infected total joint arthroplasty using customized articulating spacers. J Arthroplasty 24(4):607–613
- Shen H, Zhang X, Jiang Y, Wang Q, Chen Y, Wang Q, Shao J (2010) Intraoperatively-made cement-on-cement antibiotic-loaded articulating spacer for infected total knee arthroplasty. Knee 17(6):407–411
- Su Y-P, Lee OK, Chen W-M, Chen T-H (2009) A facile technique to make articulating spacers for infected total knee arthroplasty. J Chin Med Assoc 72(3):138–145
- 23. Penner MJ, Masri BA, CP D. (1996) Elution characteristics of vancomycin and tobramycin combined in acrylic bone-cement. J Arthroplasty 11(8):939–944
- 24. Slane J, Gietman B, Squire M (2018) Antibiotic elution from acrylic bone cement loaded with high doses of tobramycin and vancomycin. J Orthop Res 36(4):1078–1085
- Pivec R, Naziri Q, Issa K, Banerjee S, Mont MA (2014) Systematic review comparing static and articulating spacers used for revision of infected total knee arthroplasty. J Arthroplasty 29(3):553–557 e1
- Mahmud T, Lyons MC, Naudie DD, Macdonald SJ, McCalden RW (2012) Assessing the gold standard: a review of 253 two-stage revisions for infected TKA. Clin Orthop Relat Res 470(10):2730–2736
- Kubista B, Hartzler RU, Wood CM, Osmon DR, Hanssen AD, Lewallen DG (2012) Reinfection after two-stage revision for periprosthetic infection of total knee arthroplasty. Int Orthop 36(1):65–71
- Kunutsor SK, Whitehouse MR, Lenguerrand E, Blom AW, Beswick AD, Team I (2016) Re-infection outcomes following one- and two-stage surgical revision of infected knee prosthesis: a systematic review and meta-analysis. PLoS One 11(3):e0151537
- Mortazavi SM, Molligan J, Austin MS, Purtill JJ, Hozack WJ, Parvizi J (2011) Failure following revision total knee arthroplasty: infection is the major cause. Int Orthop 35(8):1157–1164

# **Publisher's Note**

Springer Nature remains neutral with regard to jurisdictional claims in published maps and institutional affiliations.

#### Ready to submit your research? Choose BMC and benefit from:

- fast, convenient online submission
- thorough peer review by experienced researchers in your field
- rapid publication on acceptance
- support for research data, including large and complex data types
- gold Open Access which fosters wider collaboration and increased citations
- maximum visibility for your research: over 100M website views per year

#### At BMC, research is always in progress.

Learn more biomedcentral.com/submissions

